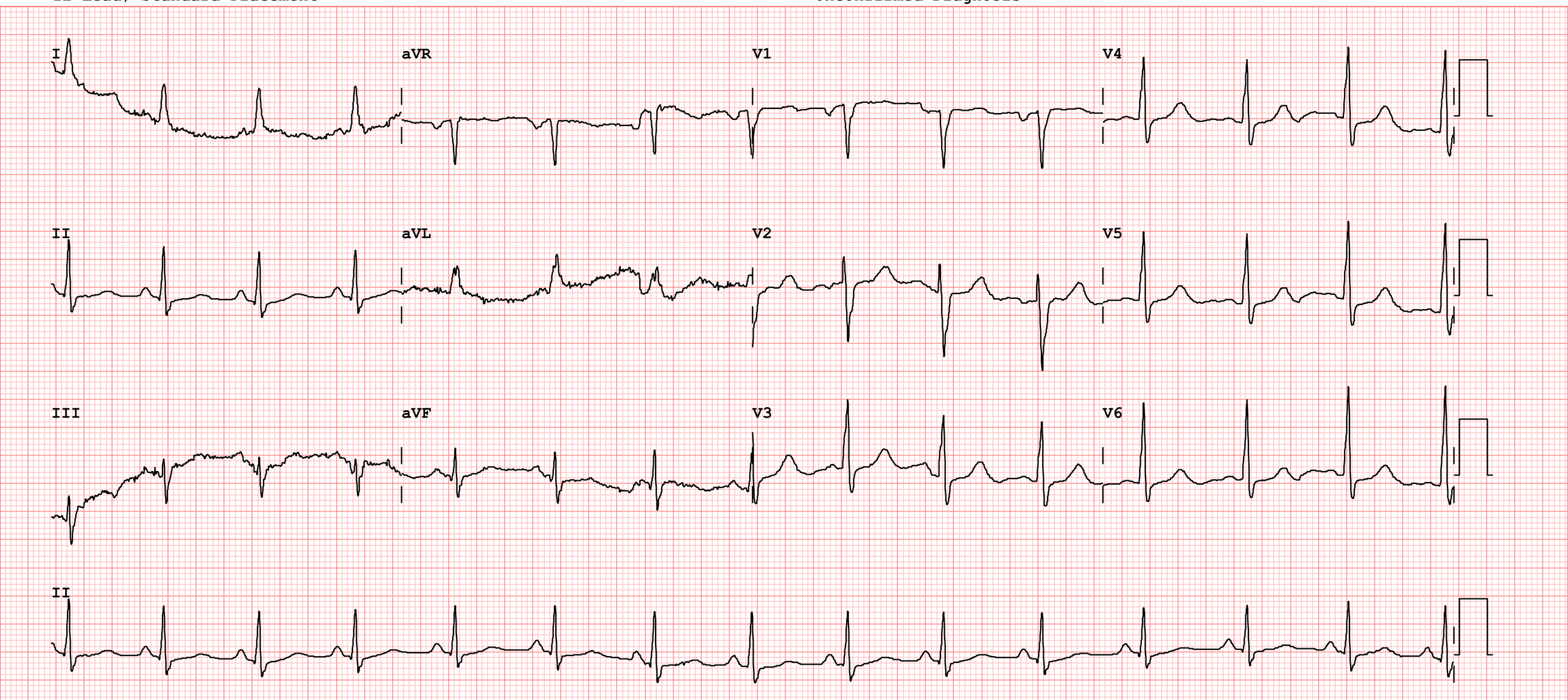
KALANI MINAZ 04/05/2022 12:56:12

55 Years Female SRINIVASA HEART CENTRE,HNK,WGL.

Rate	86	. SINUS RHYTHM	normal P axis, V-rate 50- 99
RR	698	. PROBABLE LEFT ATRIAL ENLARGEMENT	P >50mS, <-0.10mV V1
PR	153	. BORDERLINE PROLONGED QT INTERVAL	QTc >485mS
QRSD	105		
QT	414		
QTcB	496		
QTcF	467		
--AXIS--			
P	53		
QRS	-9		
T	88		

- BORDERLINE ECG -

12 Lead; Standard Placement Unconfirmed Diagnosis



Device: Speed: 25 mm/sec Limb: 10 mm/mV Chest: 10.0 mm/mV F 60~ 0.15-150 Hz 100B CL P?